

1/10

FIG. 1

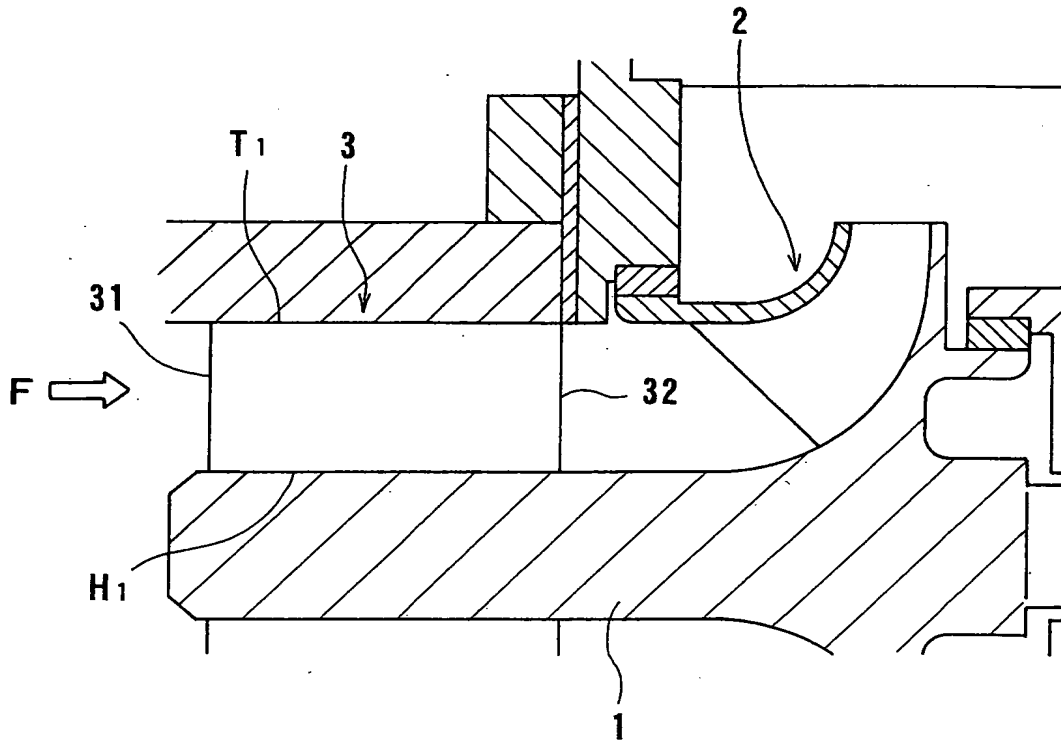

FIG. 2

DOWNSTREAM OF REGION IN THE VICINITY OF THROAT

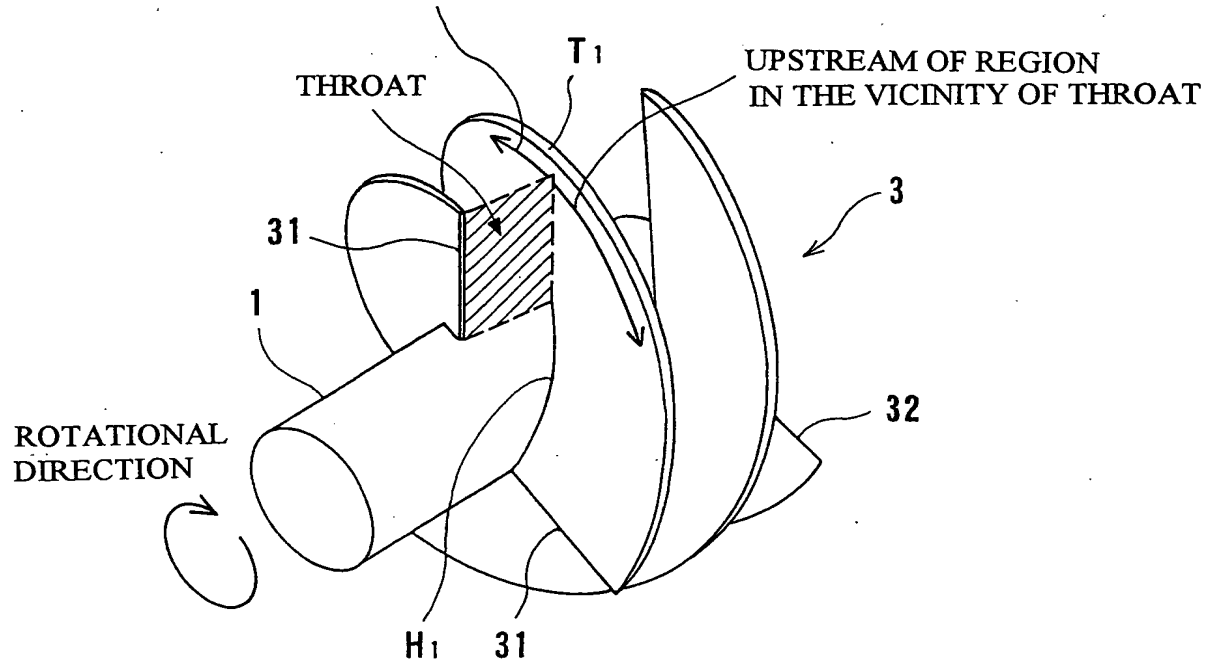

FIG. 3A

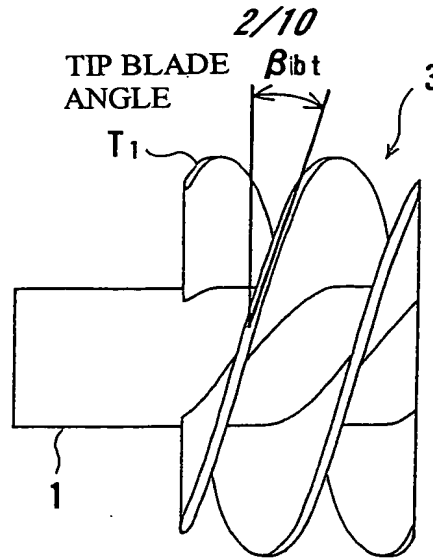

FIG. 3B

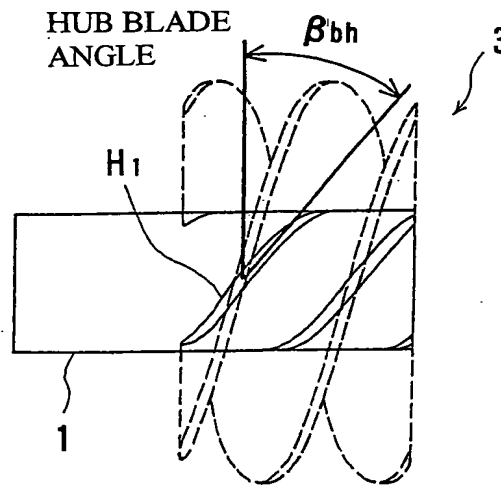

FIG. 3C



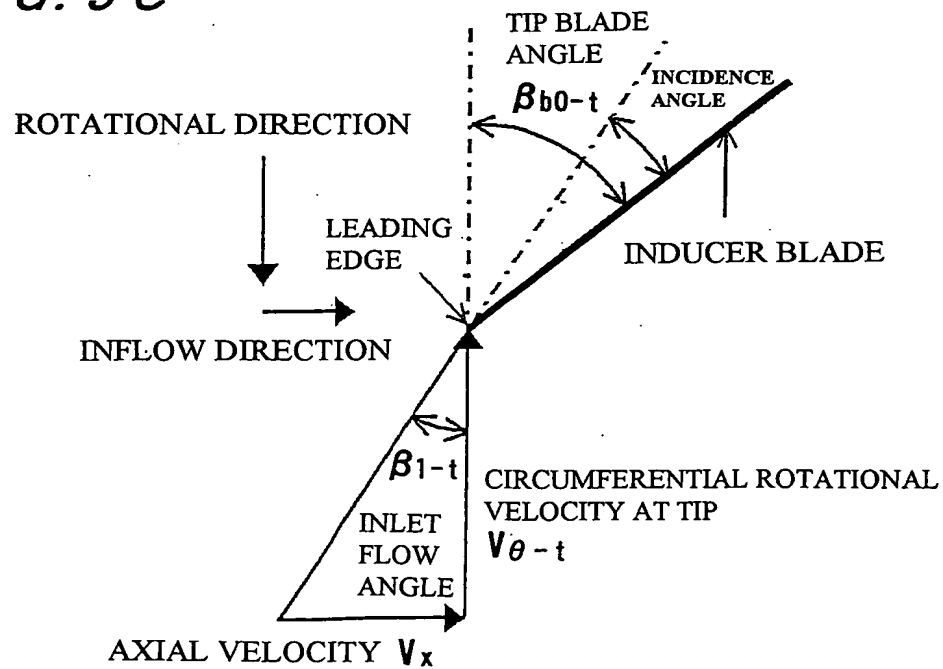

3/10

FIG. 4A

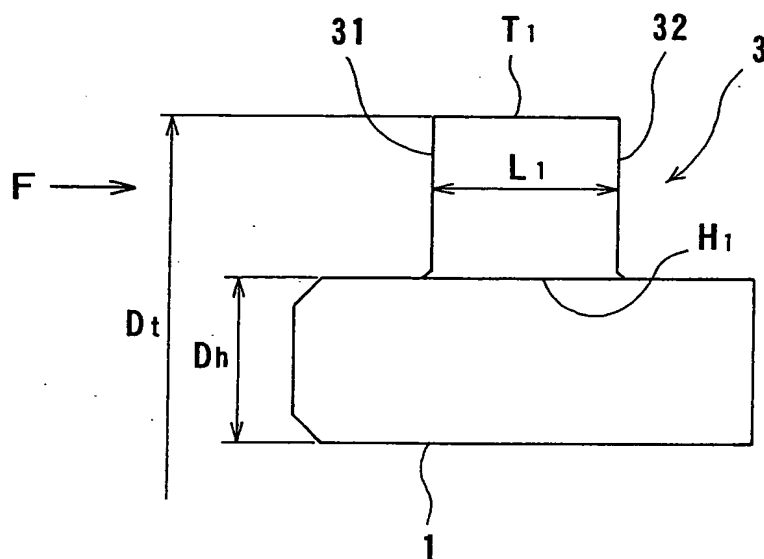

FIG. 4B



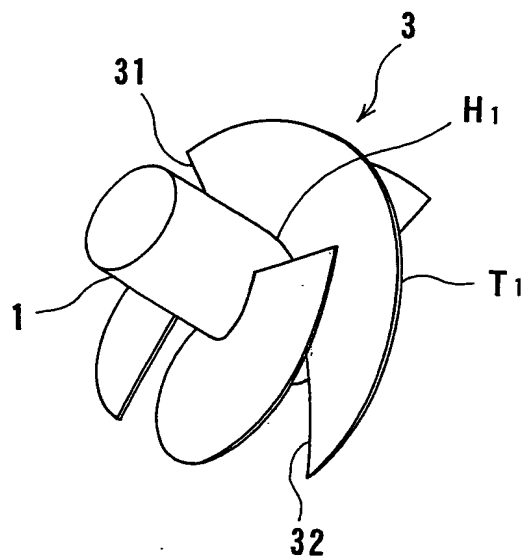

4/10

FIG. 5A

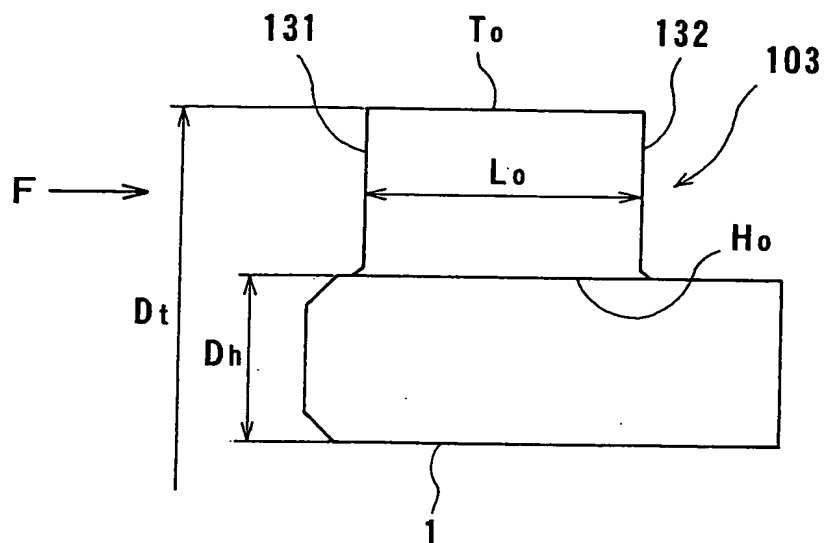

FIG. 5B



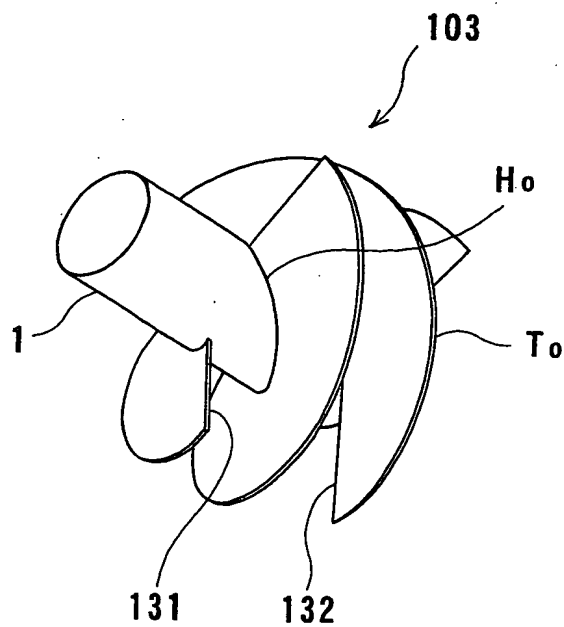

5/10

FIG. 6A

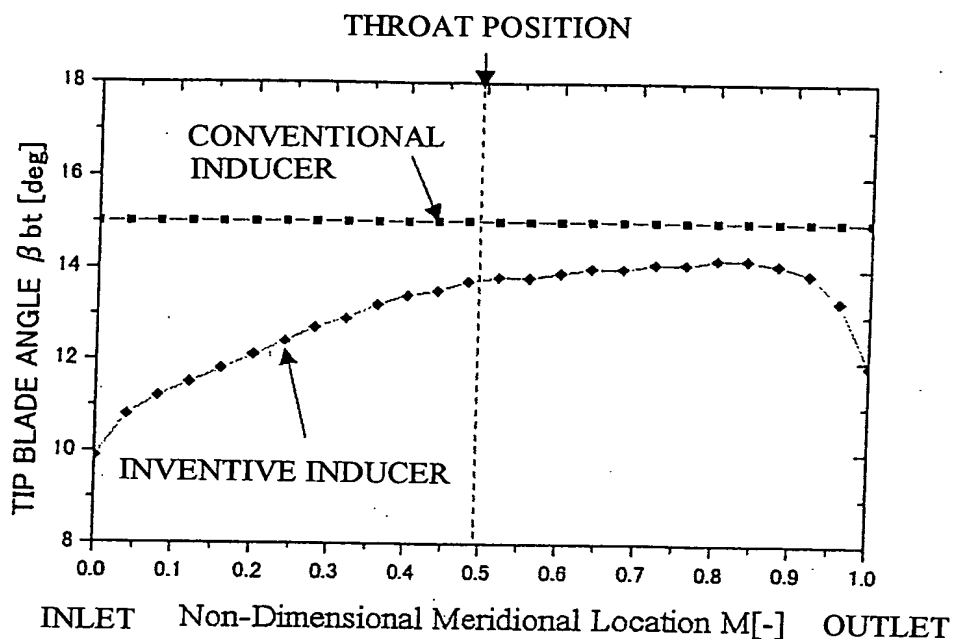

FIG. 6B



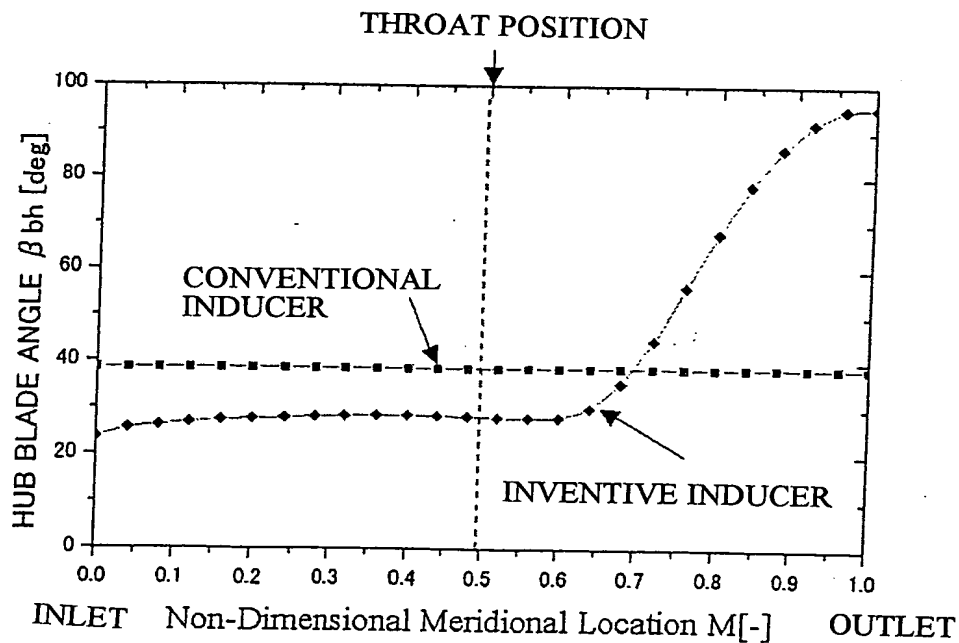

6/10

FIG. 7A

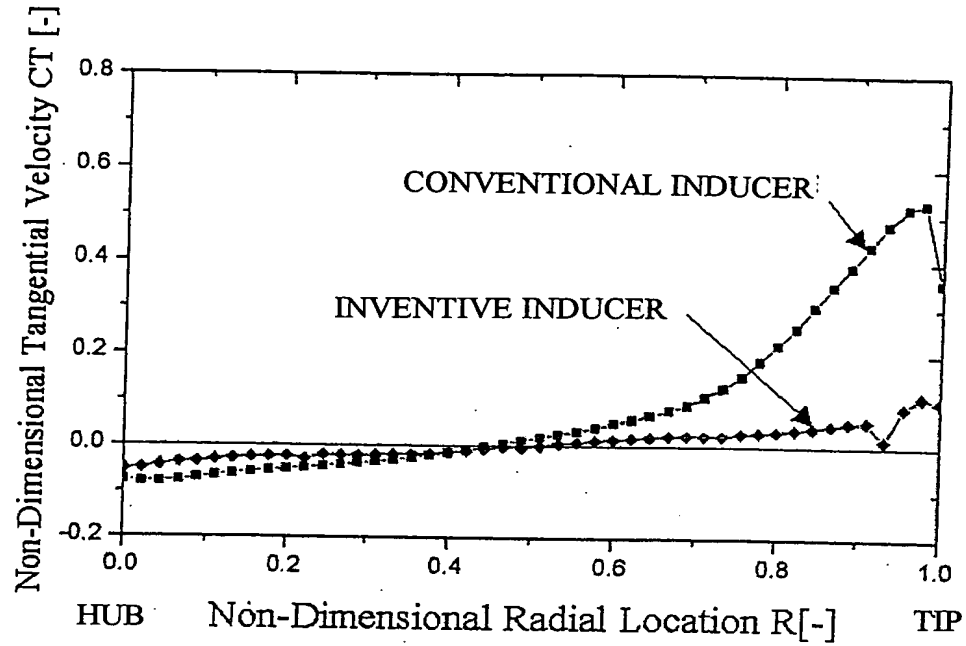

FIG. 7B



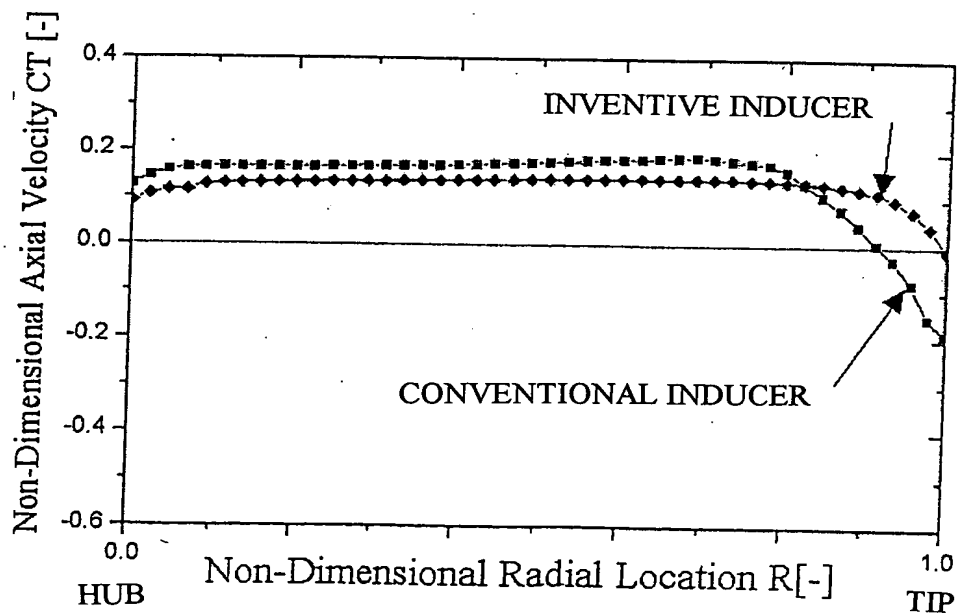

7/10

FIG. 8A

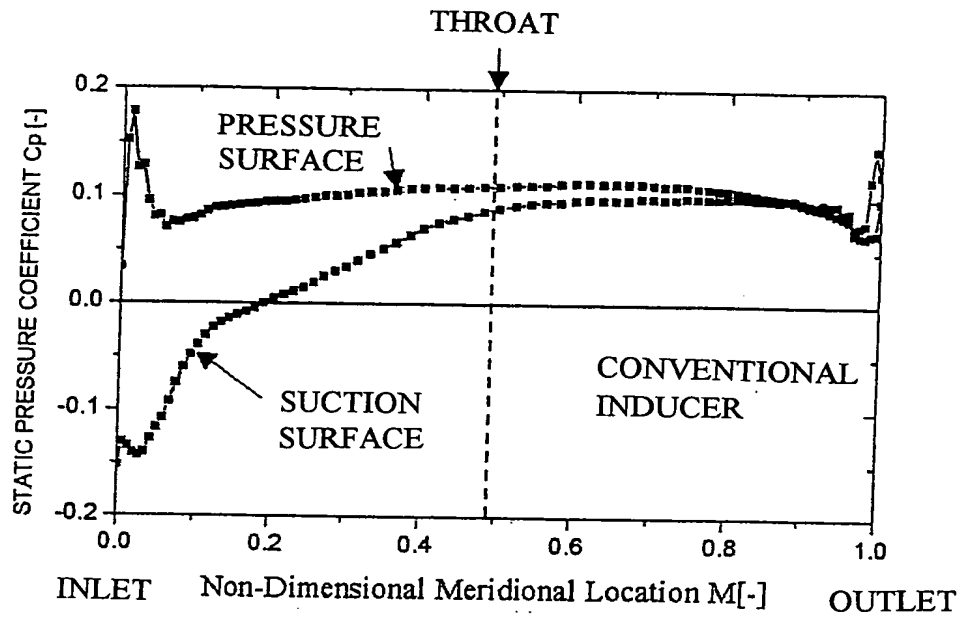

FIG. 8B



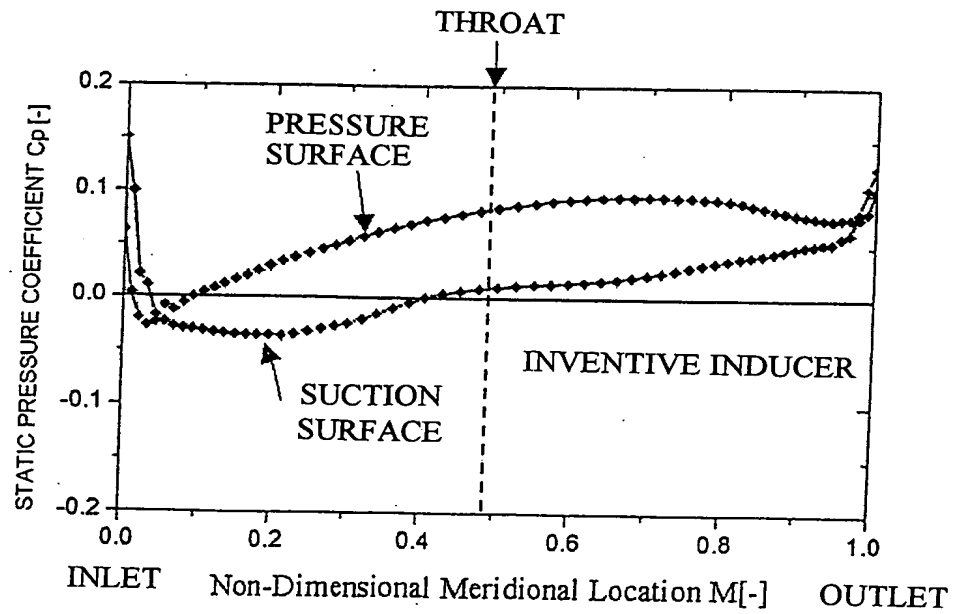

8/10

FIG. 9A

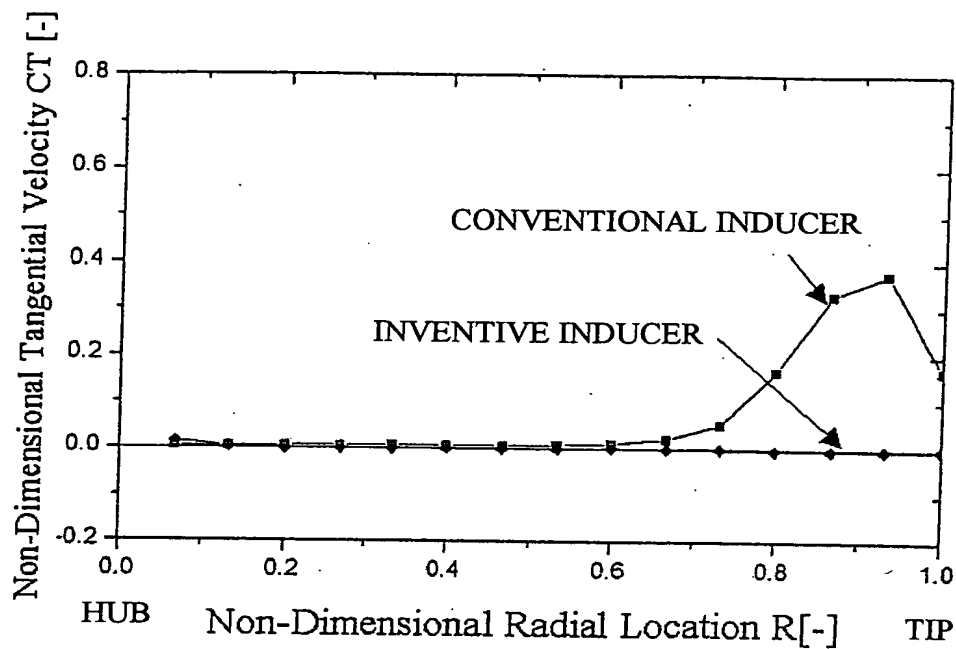

FIG. 9B





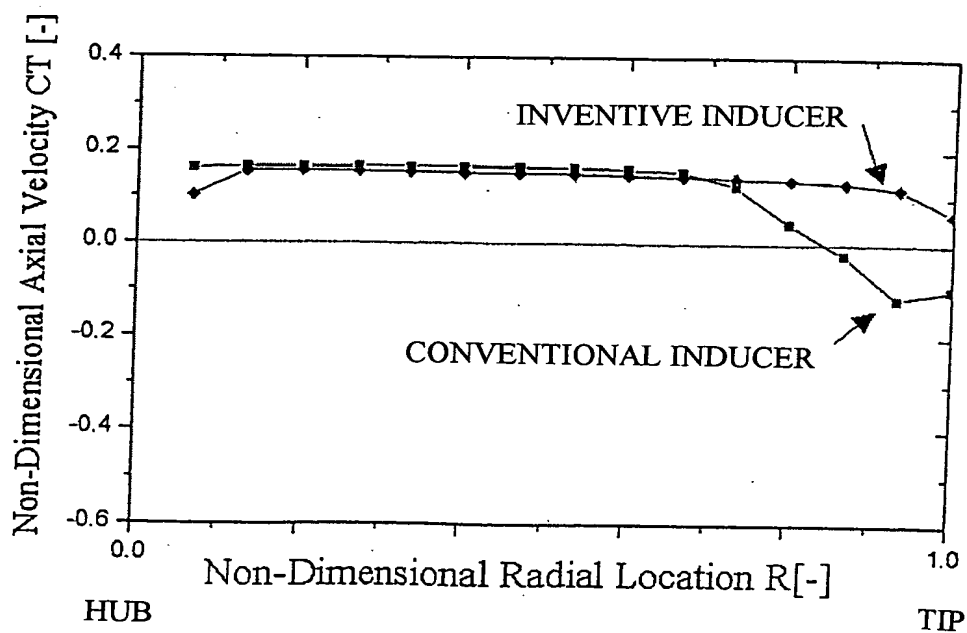

9/10

FIG. 10



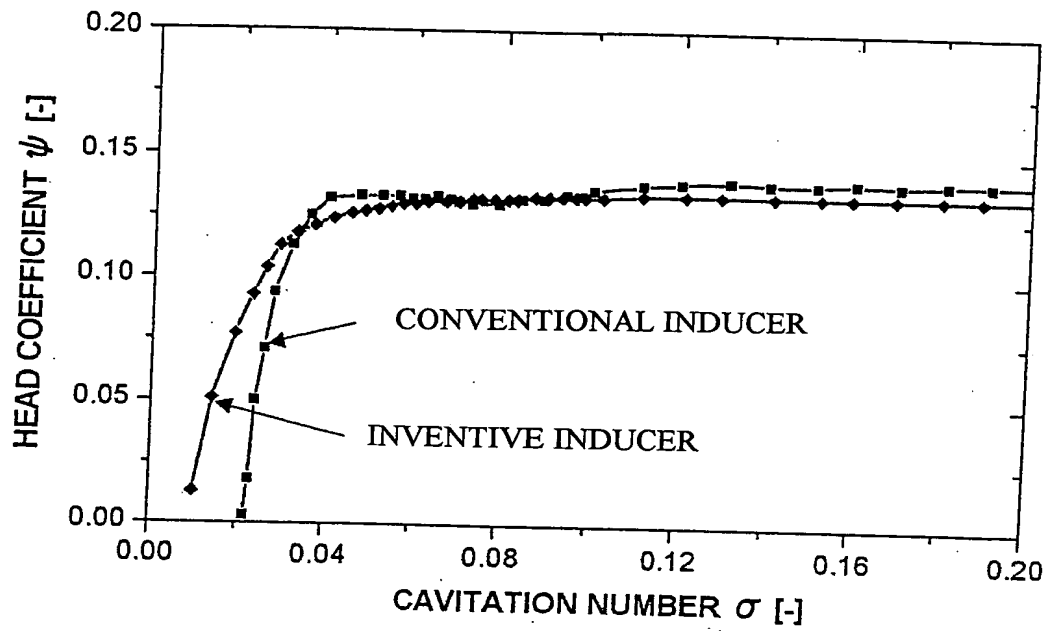

10/10

**FIG. 11A**



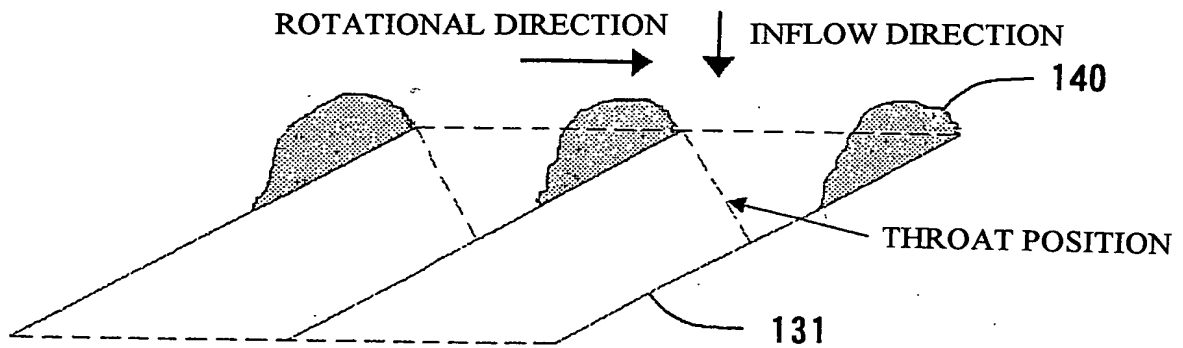

**FIG. 11B**

